АНОМАЛИЯ РАЗВИТИЯ МОЧЕПОЛОВОЙ СИСТЕМЫ



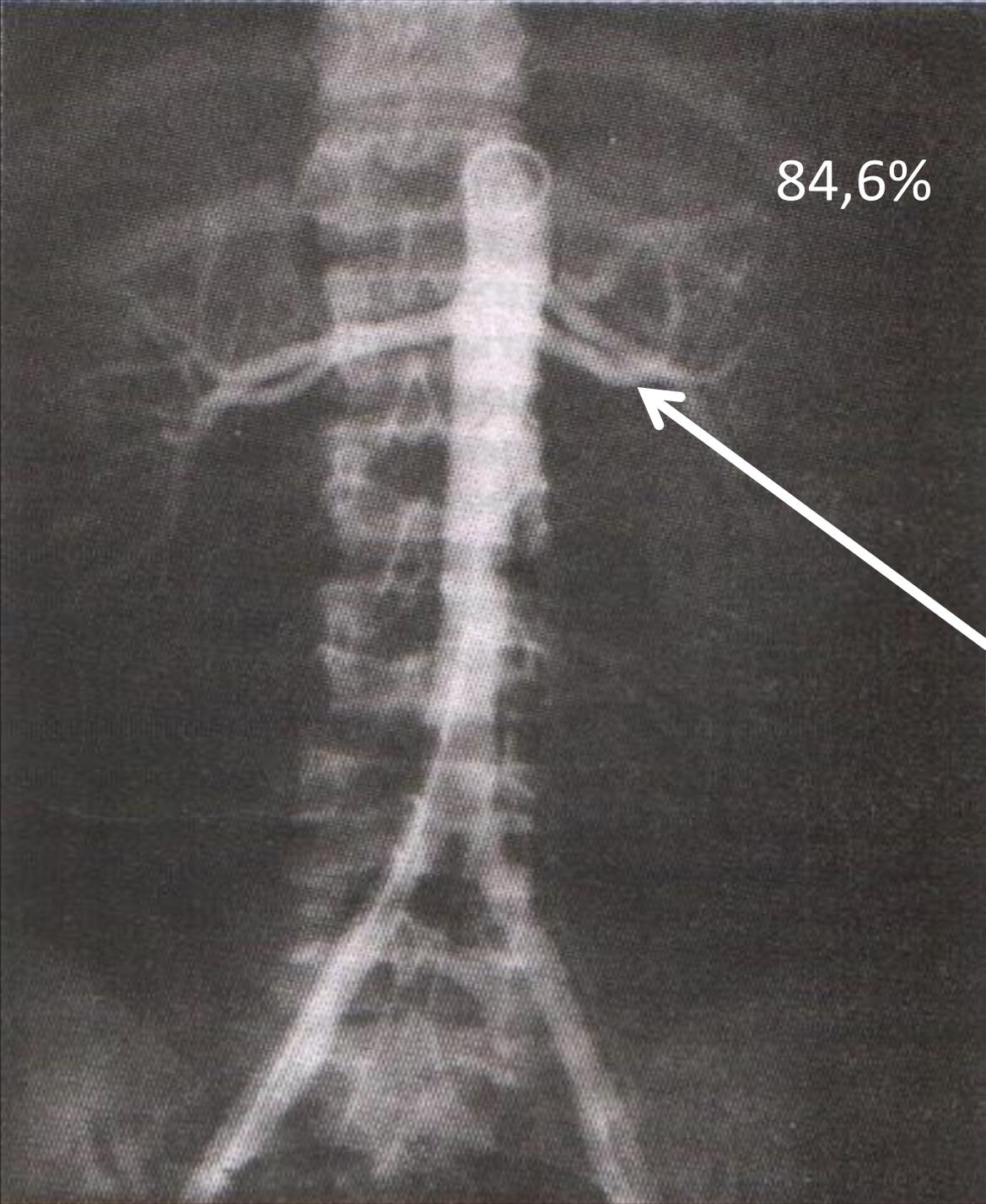

84,6%

2

Двойная почечная артерия



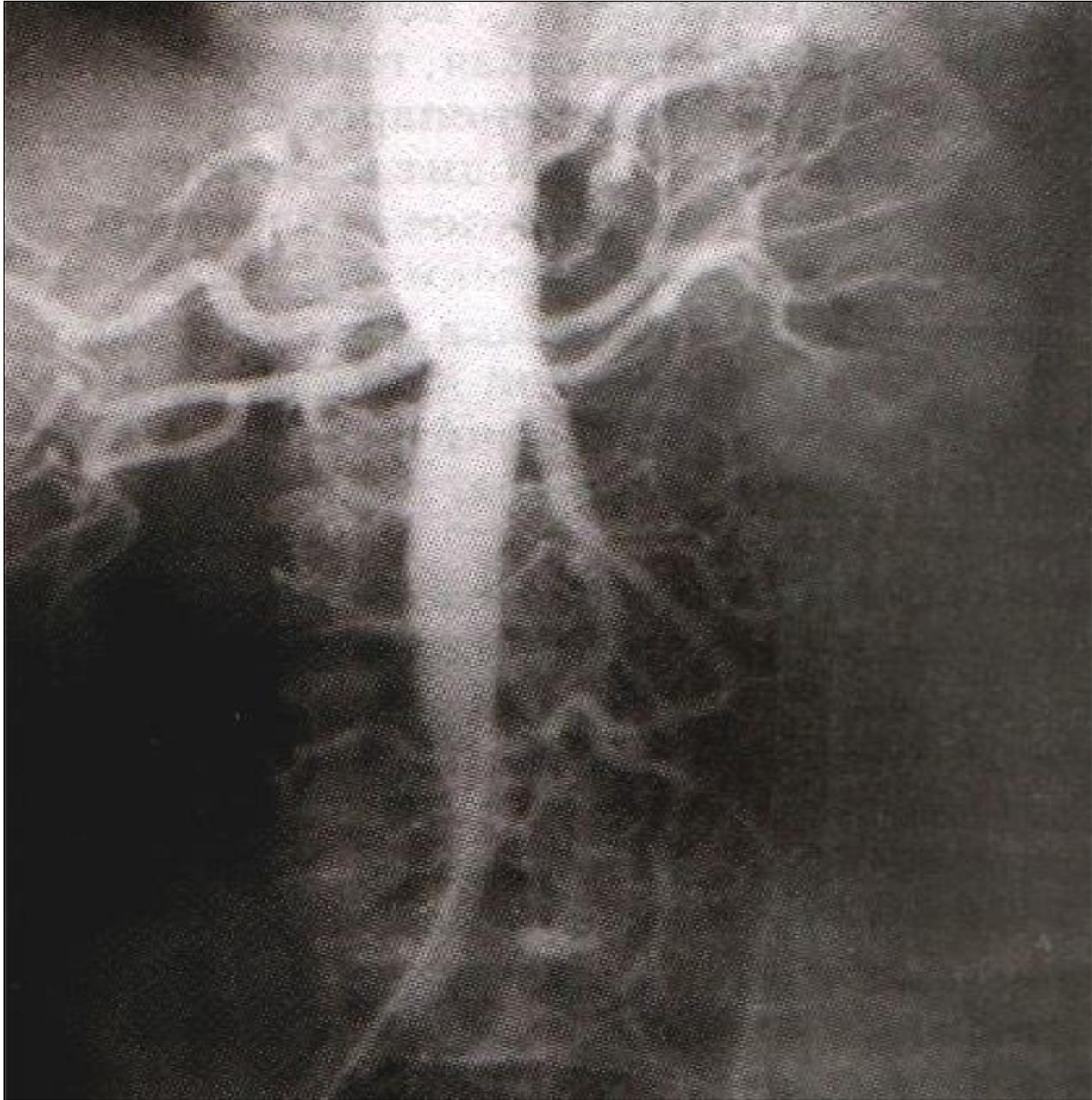

Артериовенозная фистула и аплазия почки



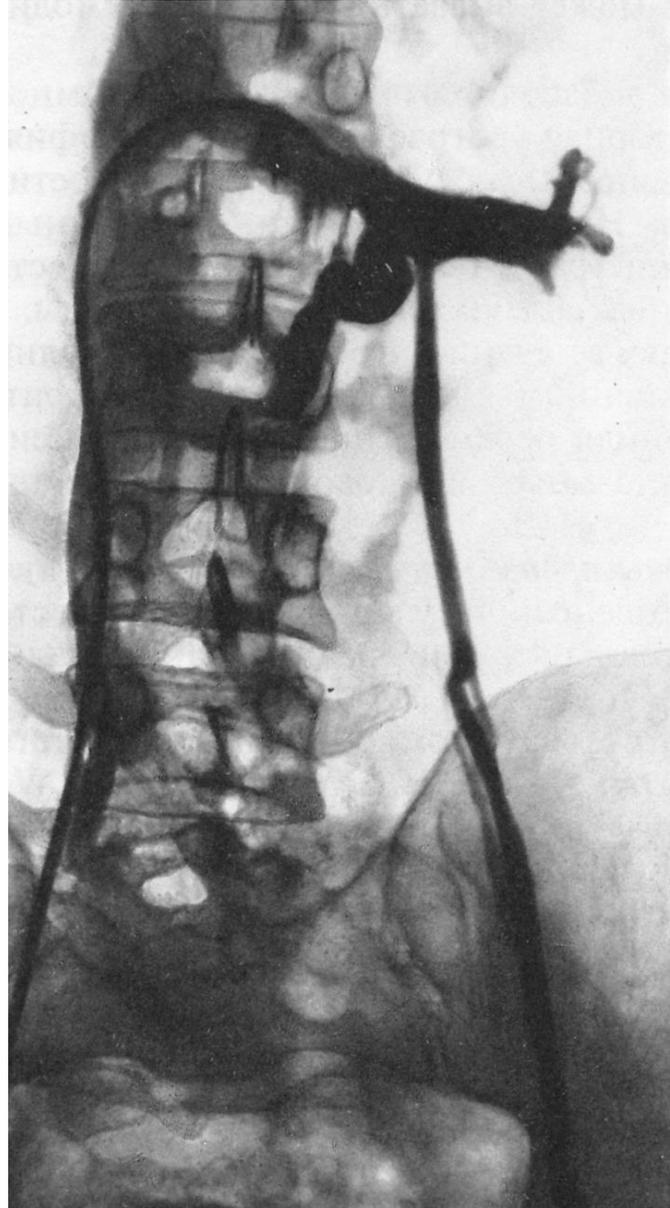

5



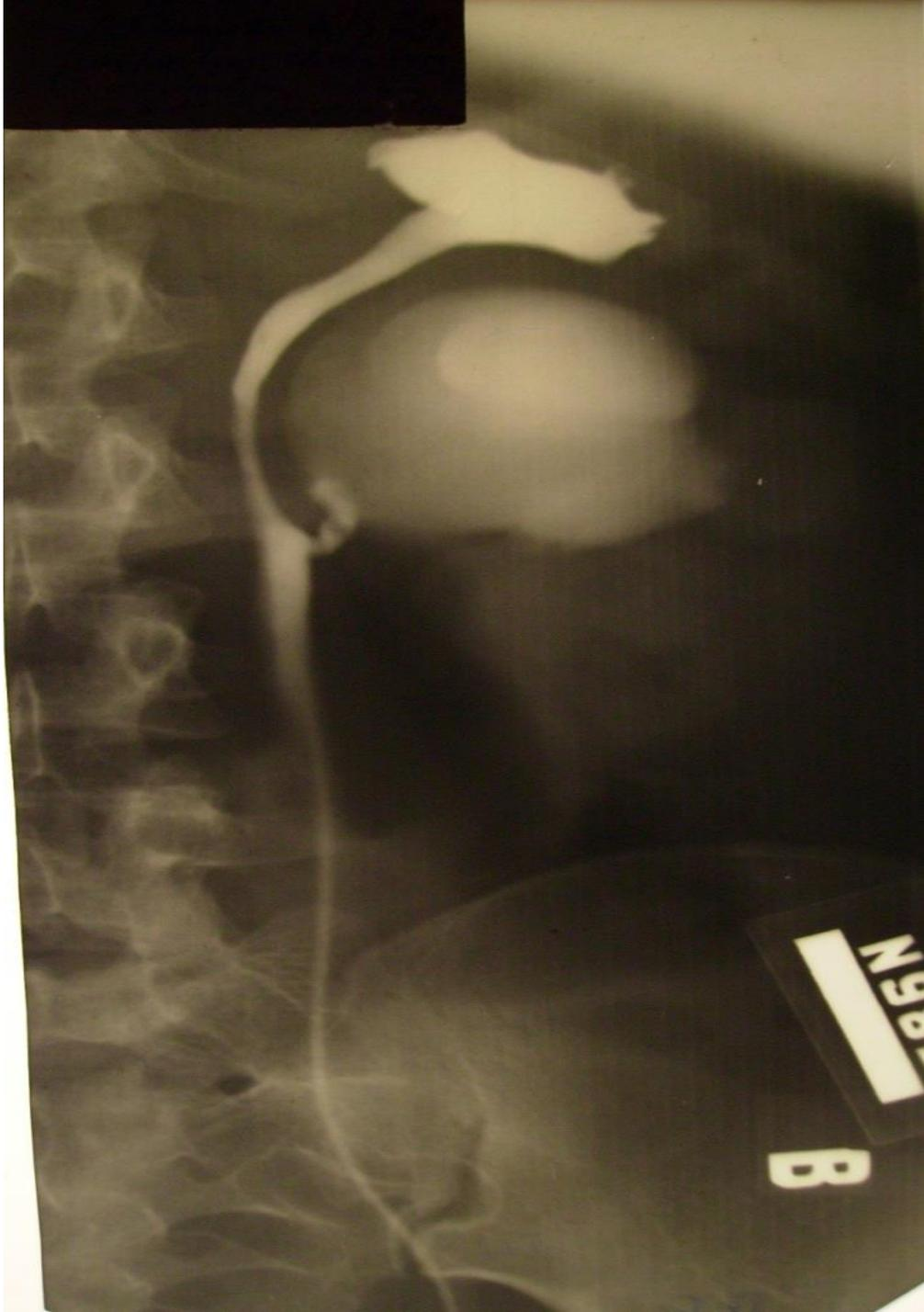

6



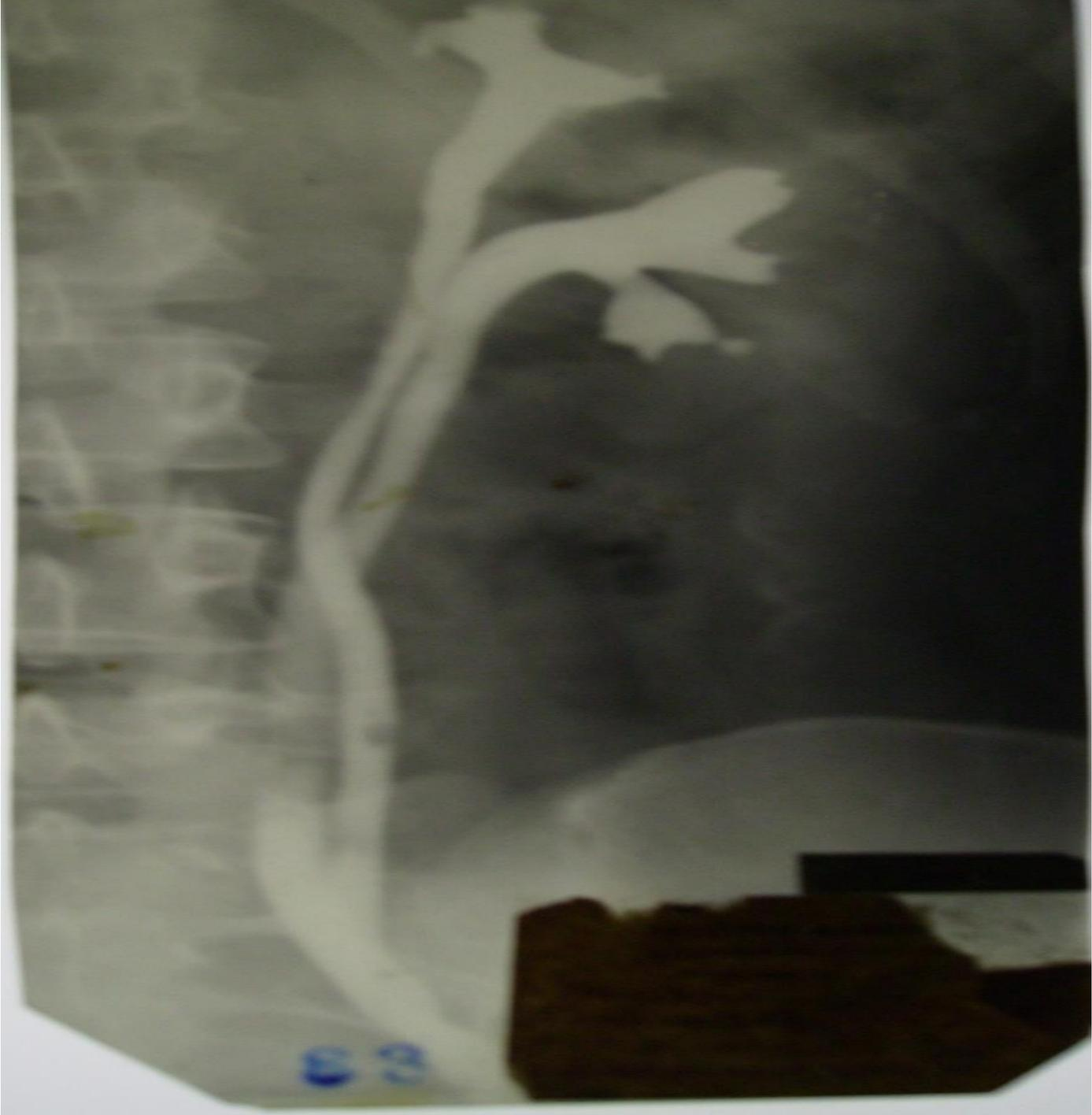

7



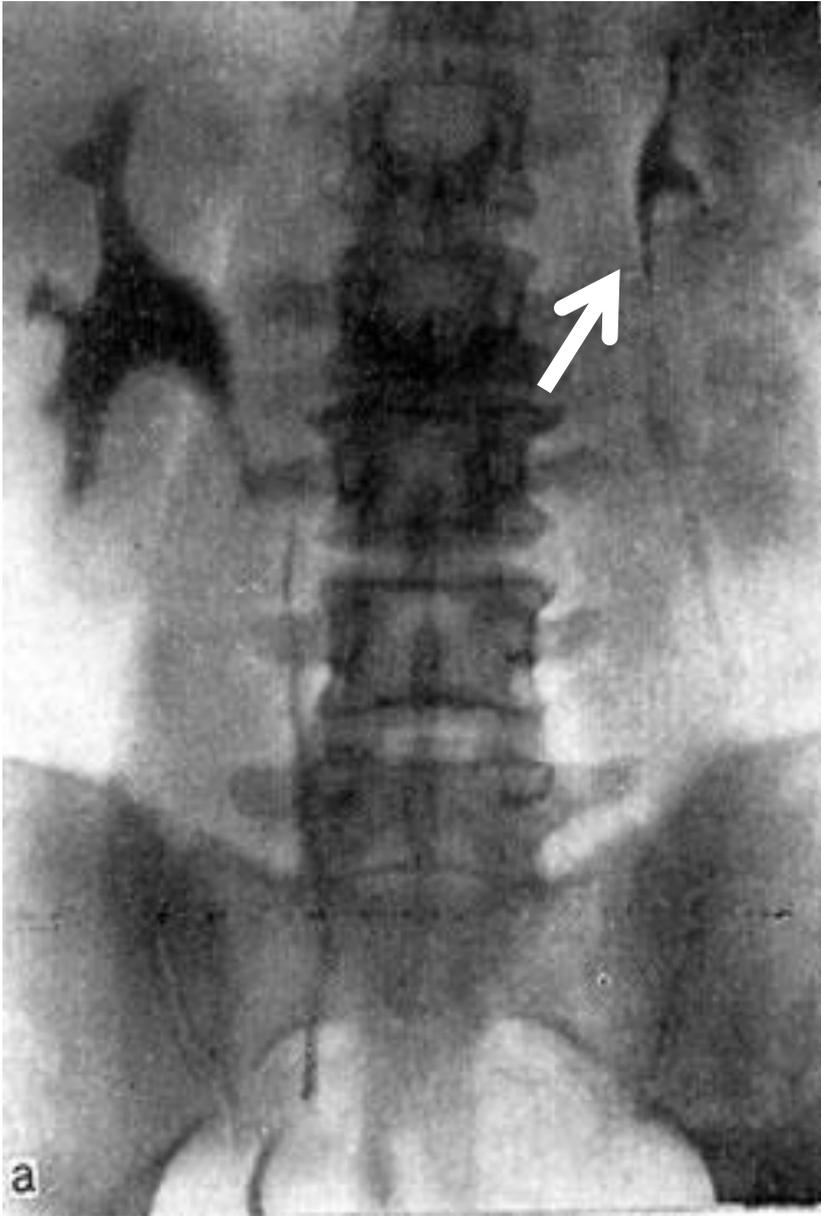

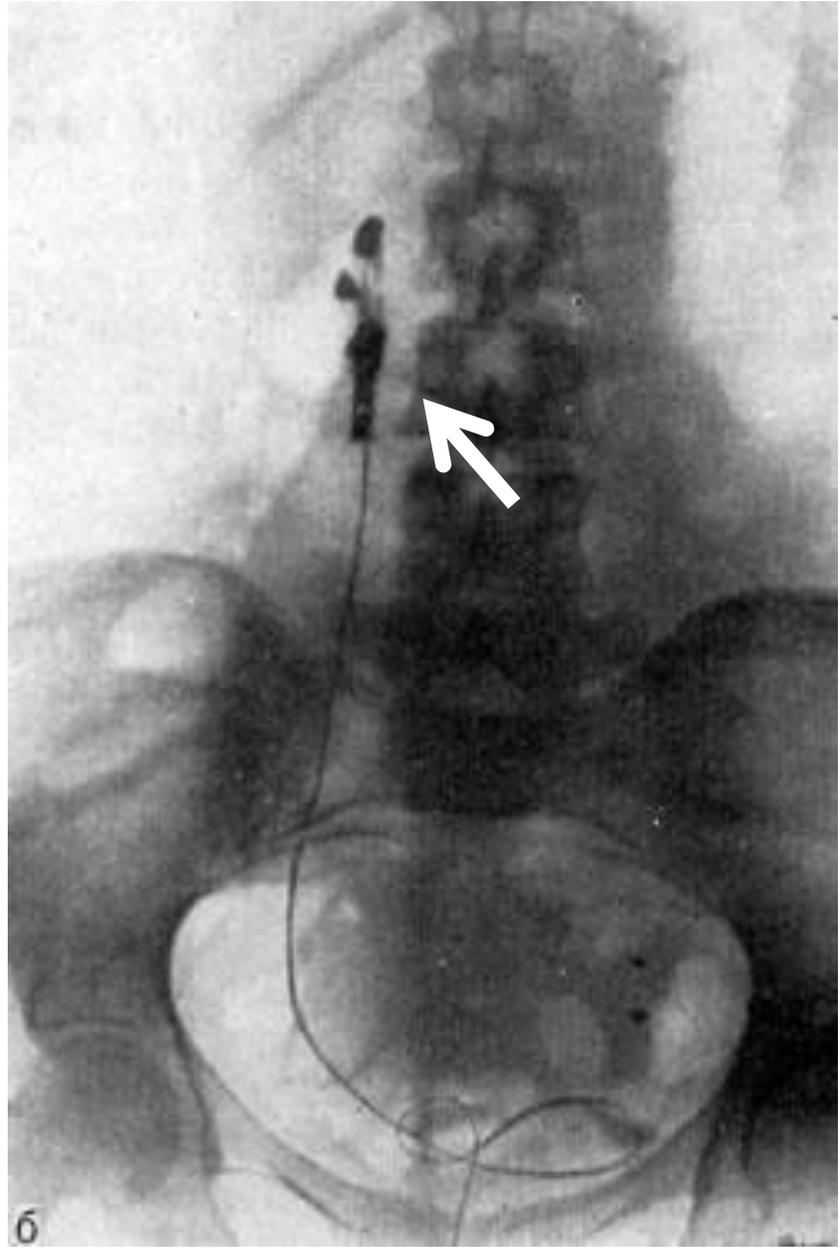

8



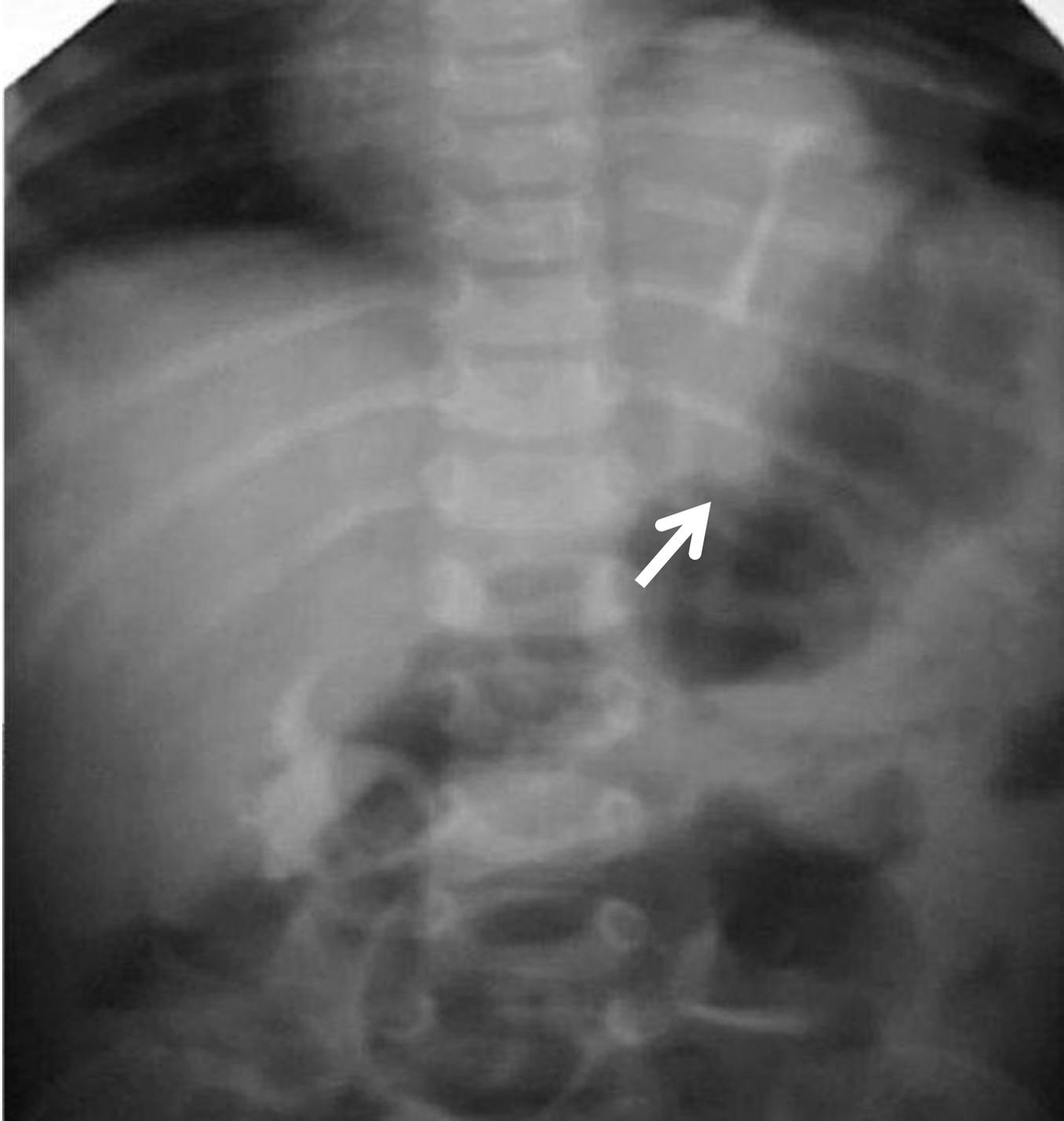

Повздошная дистопия



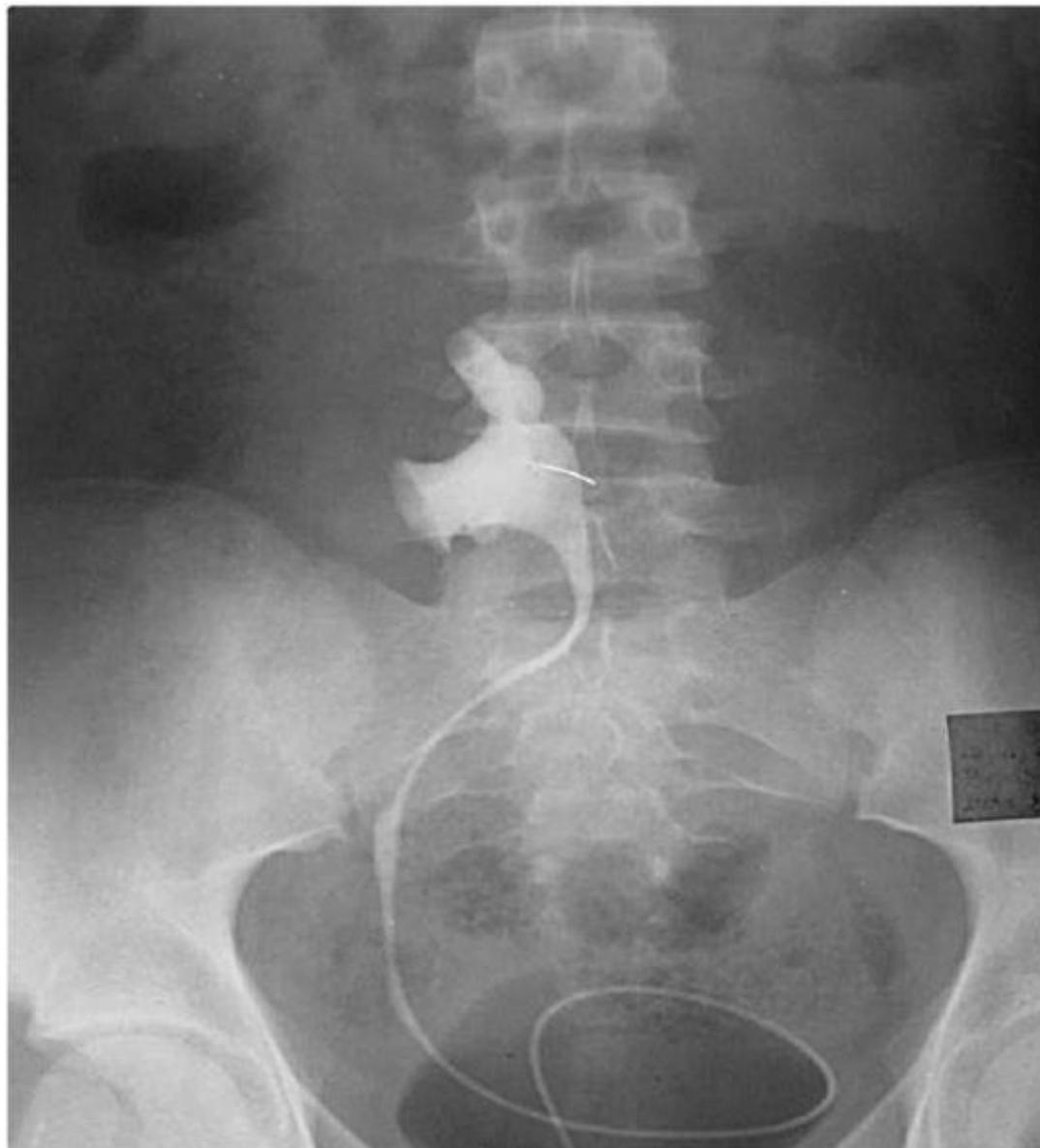

Галетообразная почка



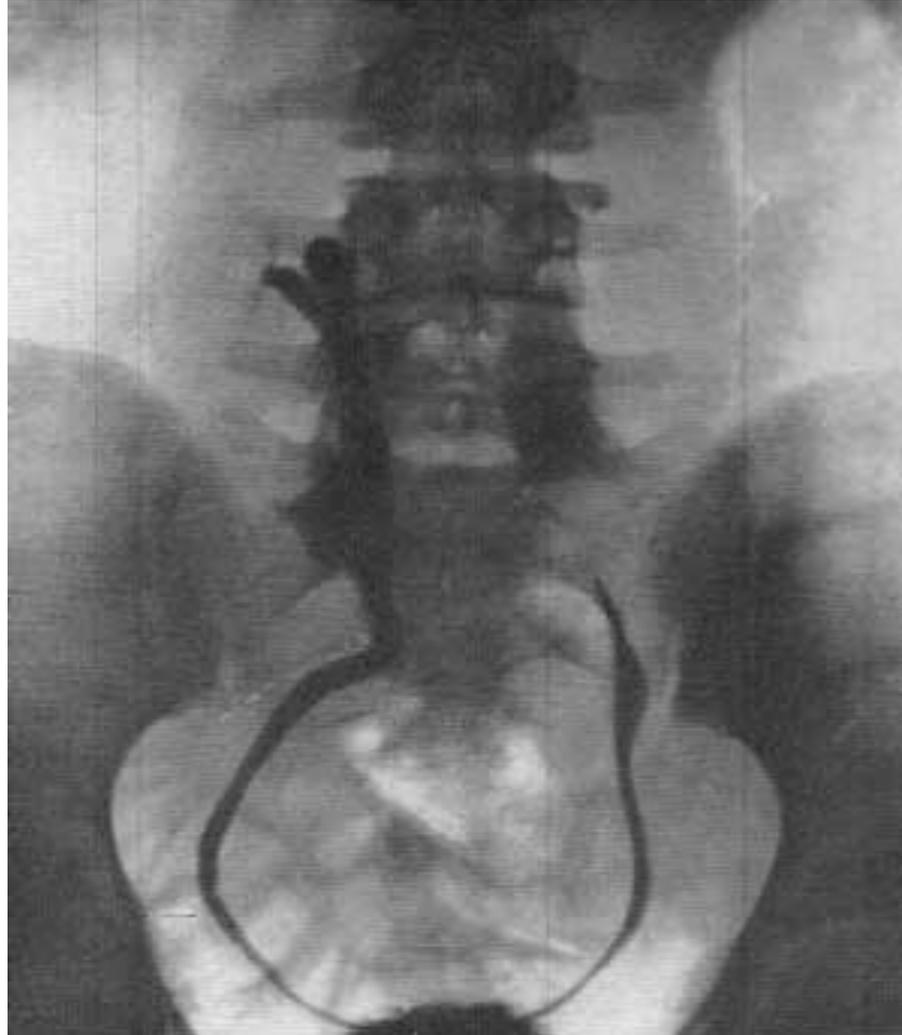

S-образная и L-образная почки



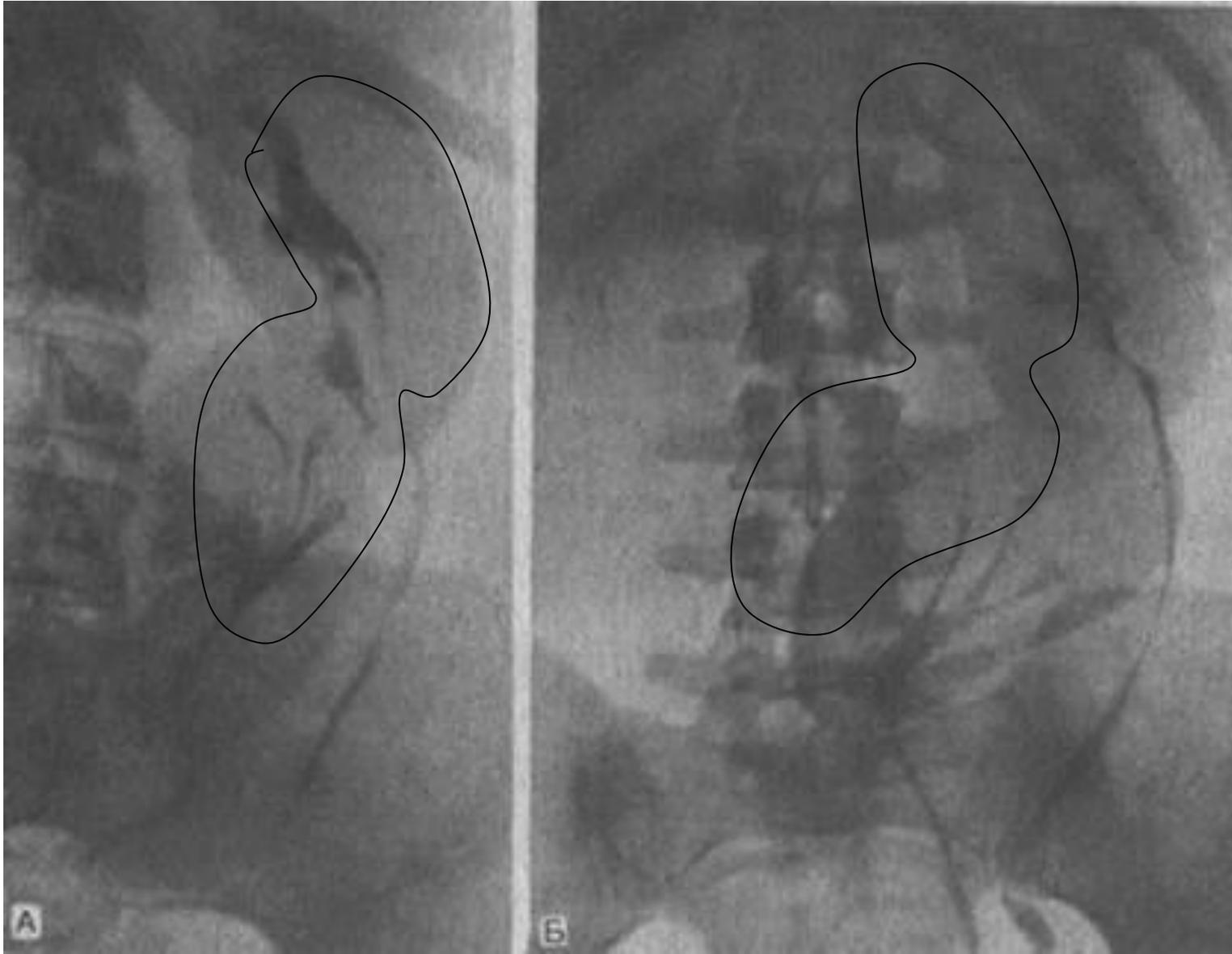

13

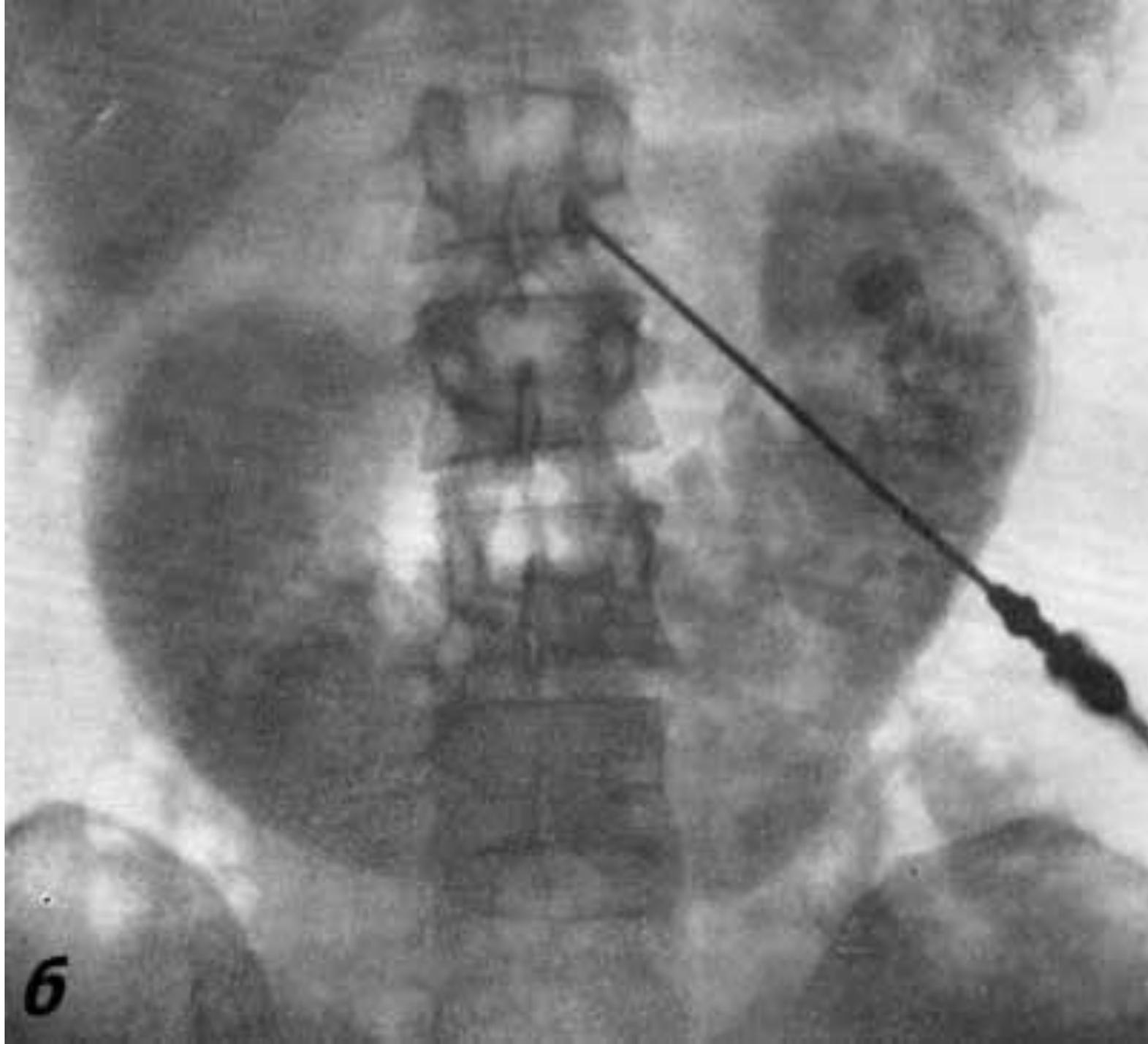

6

14



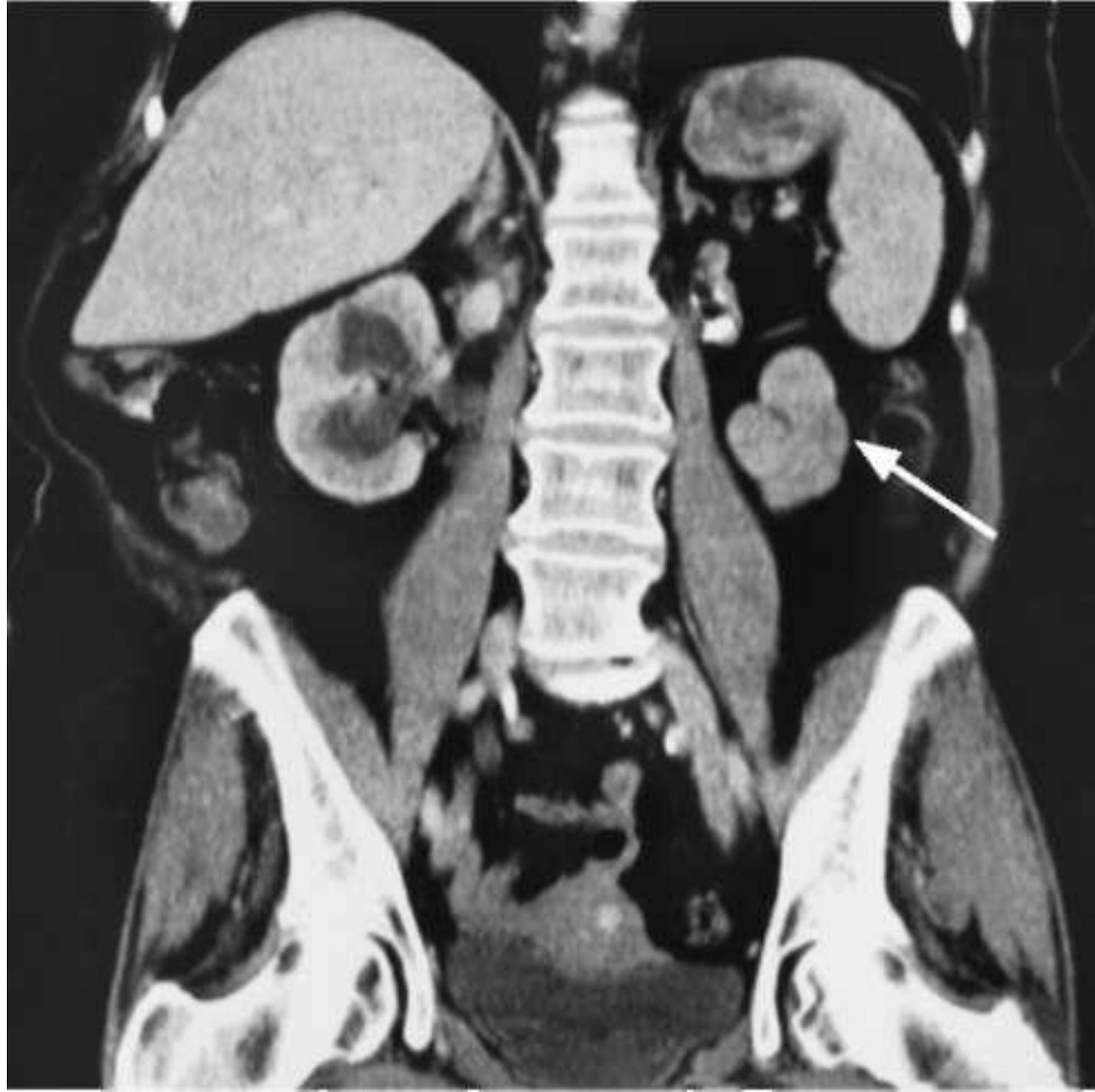

15



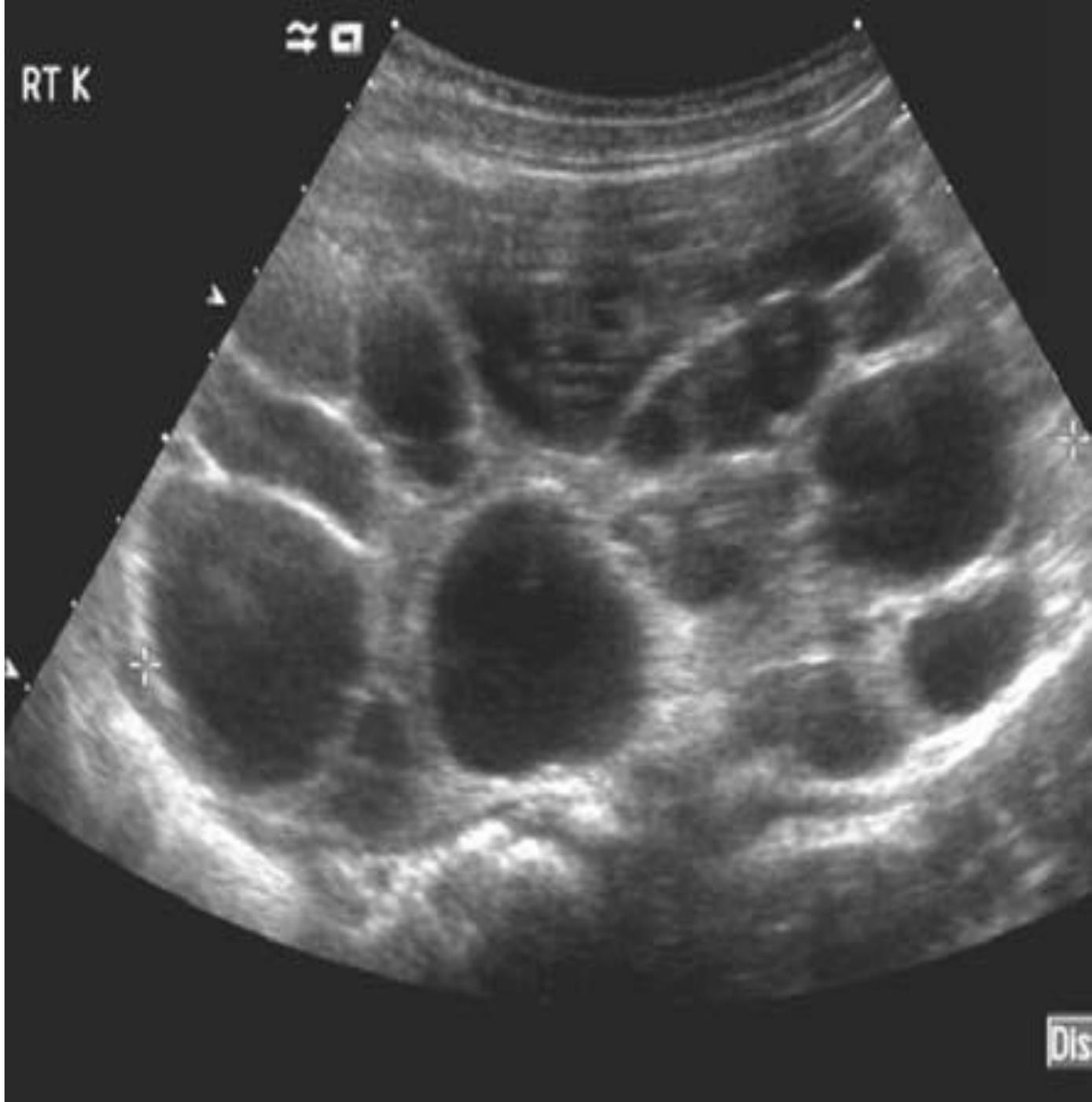

16



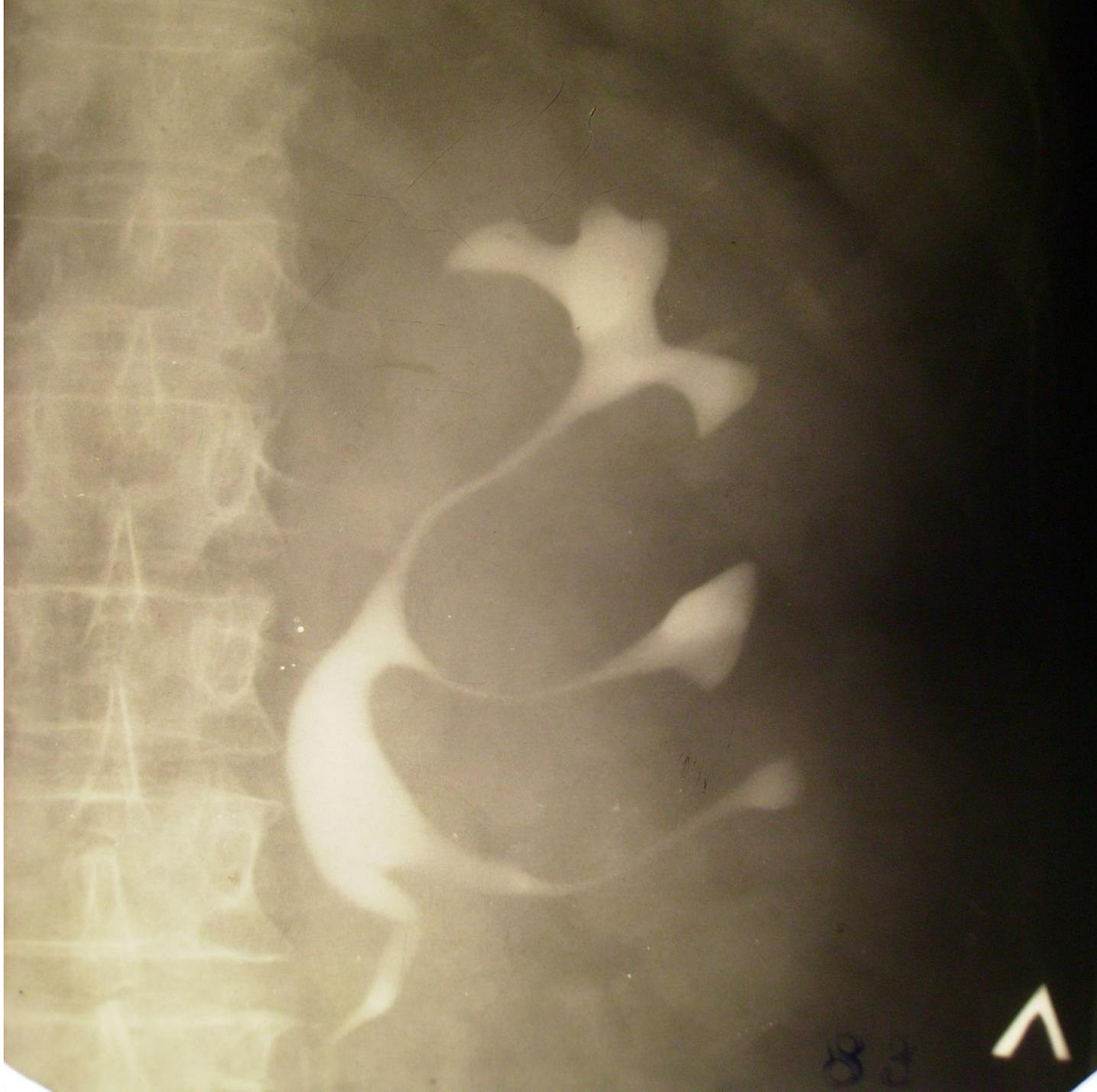

17



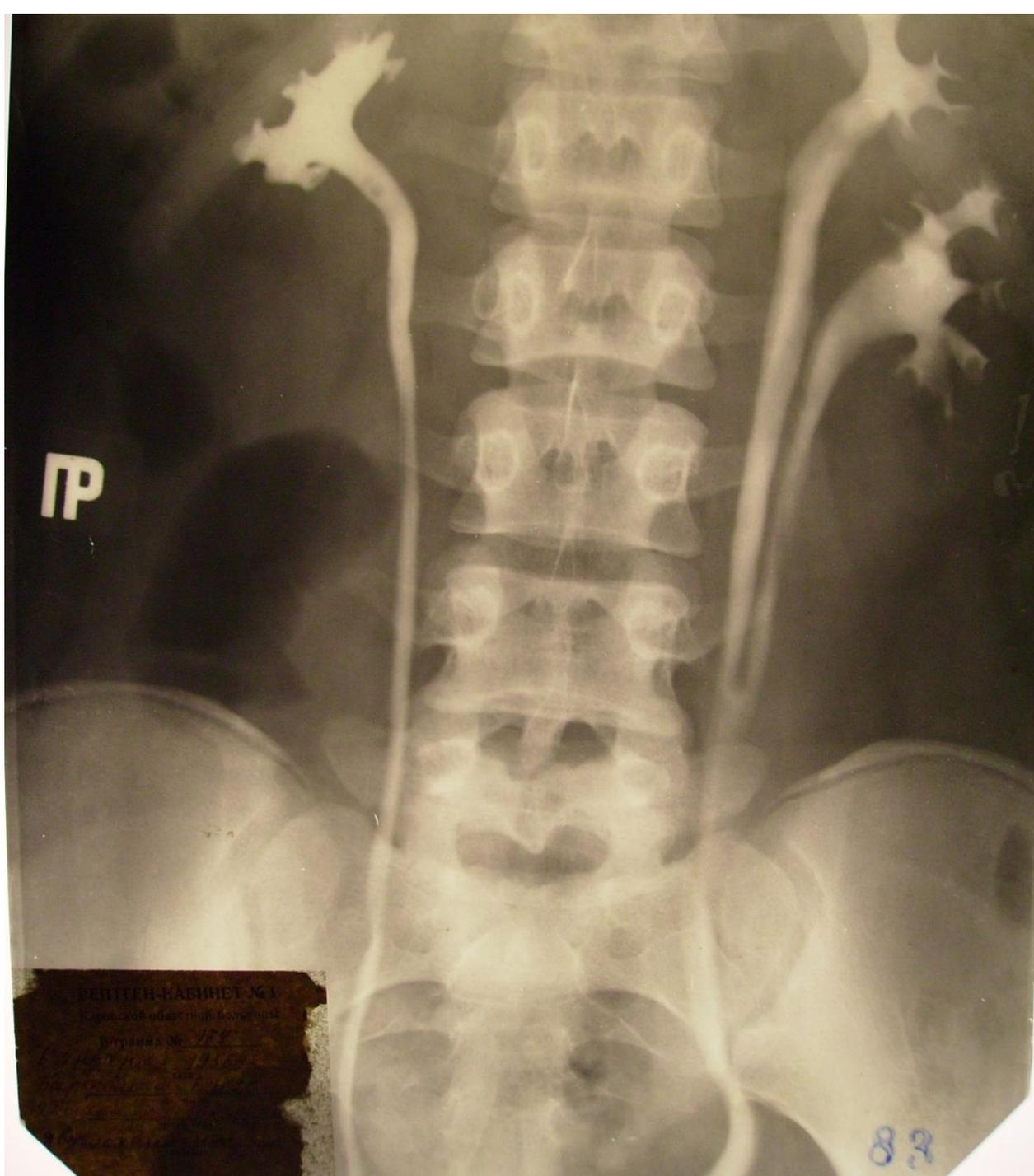

18



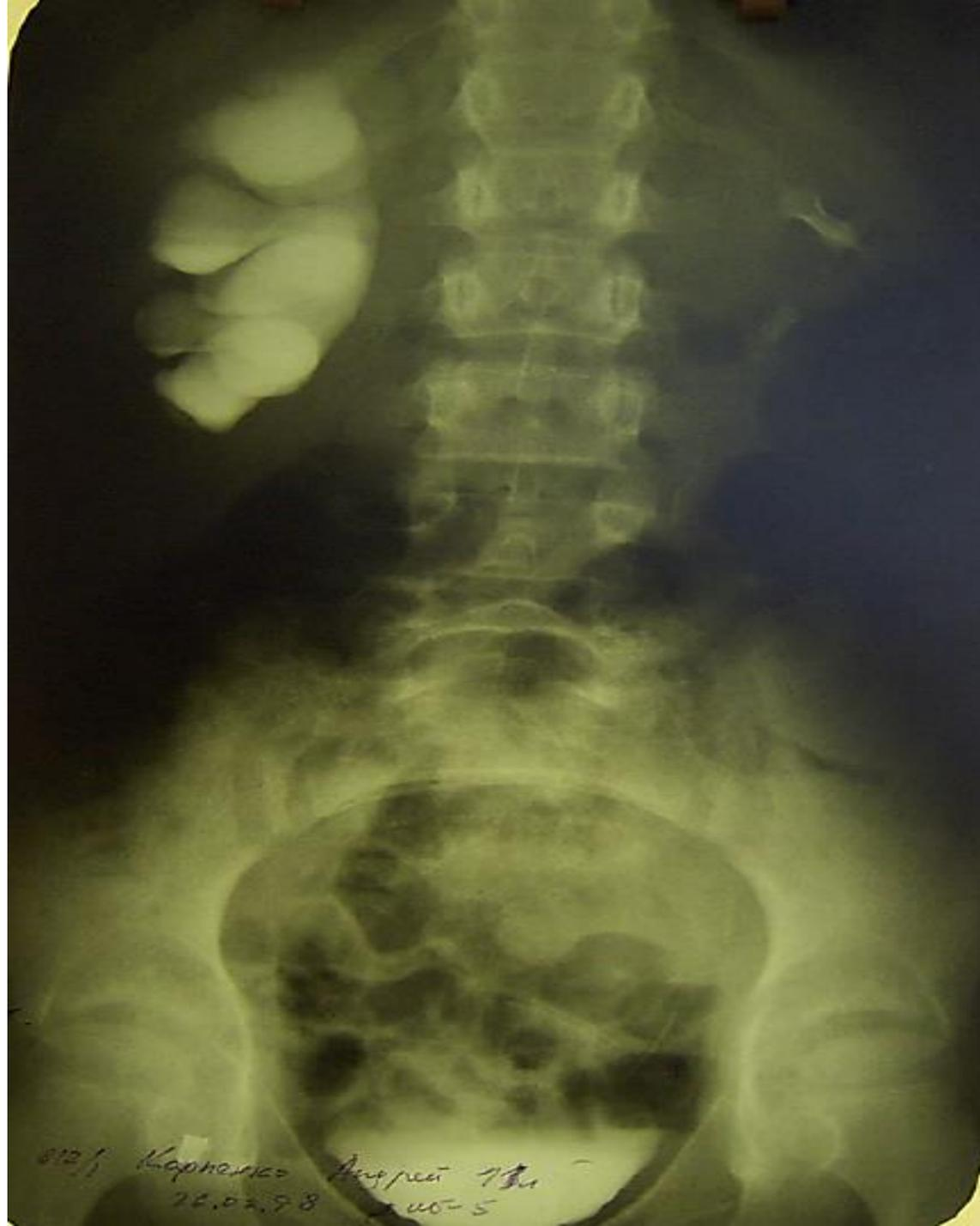

19



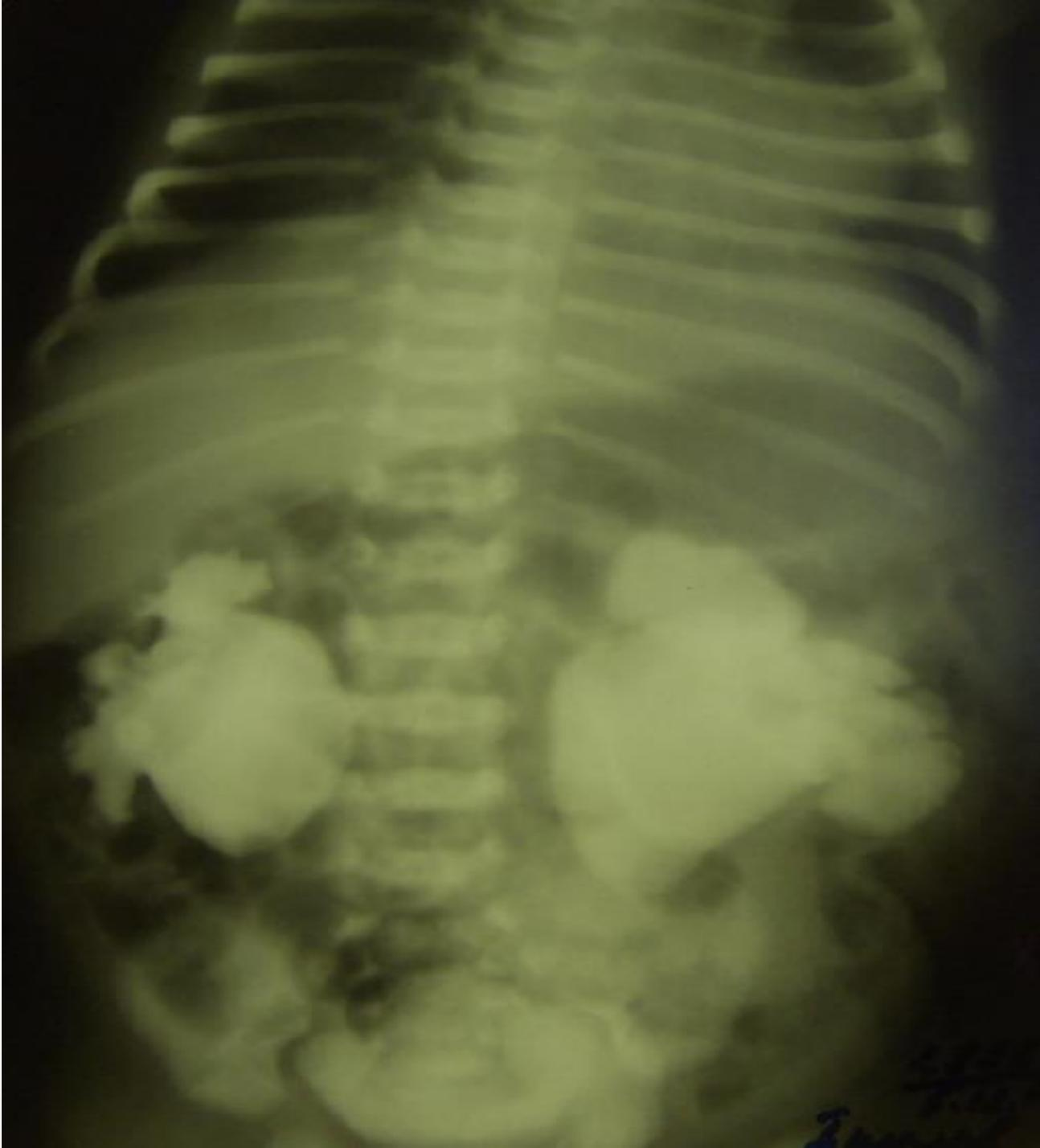

20

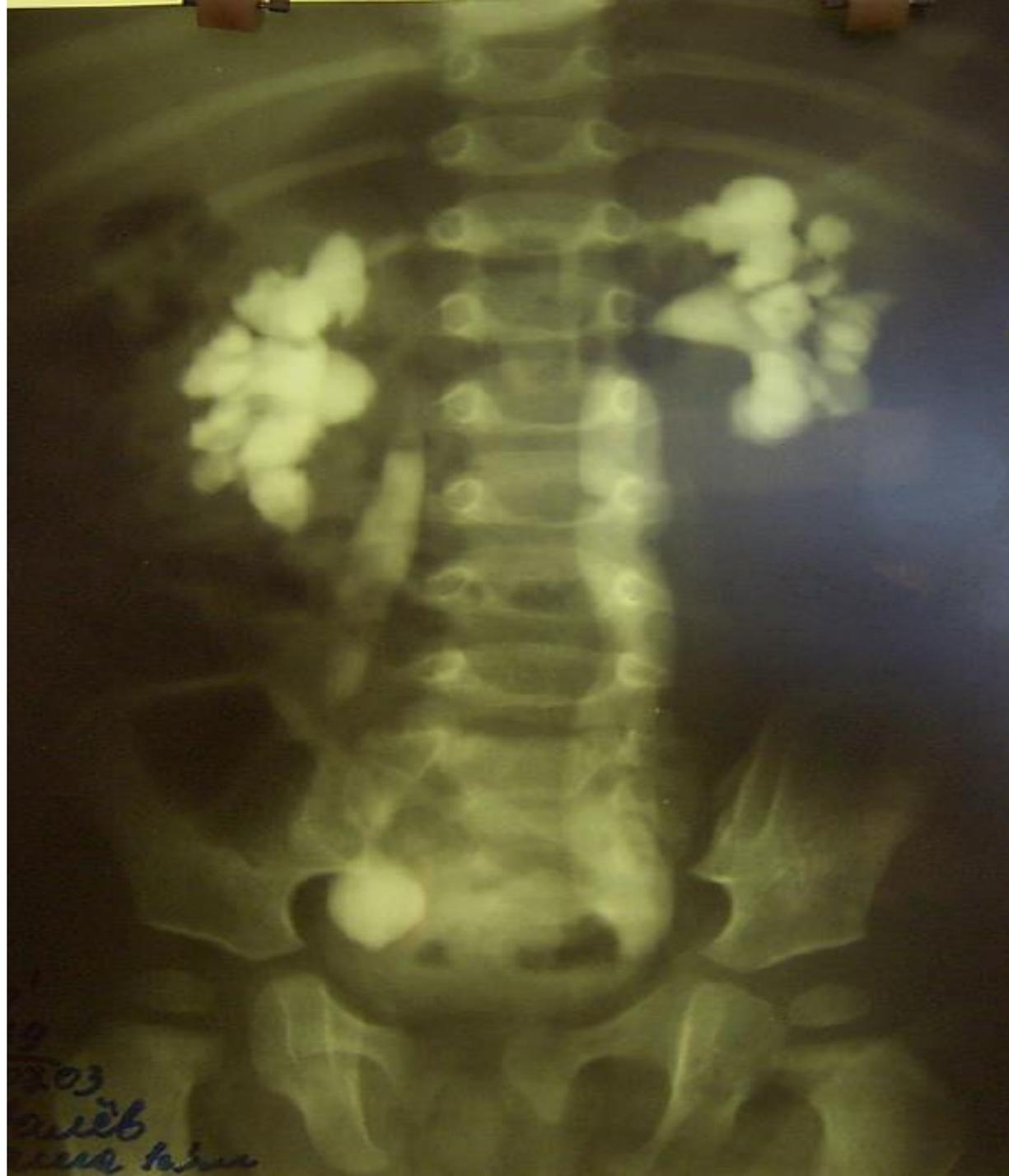

21



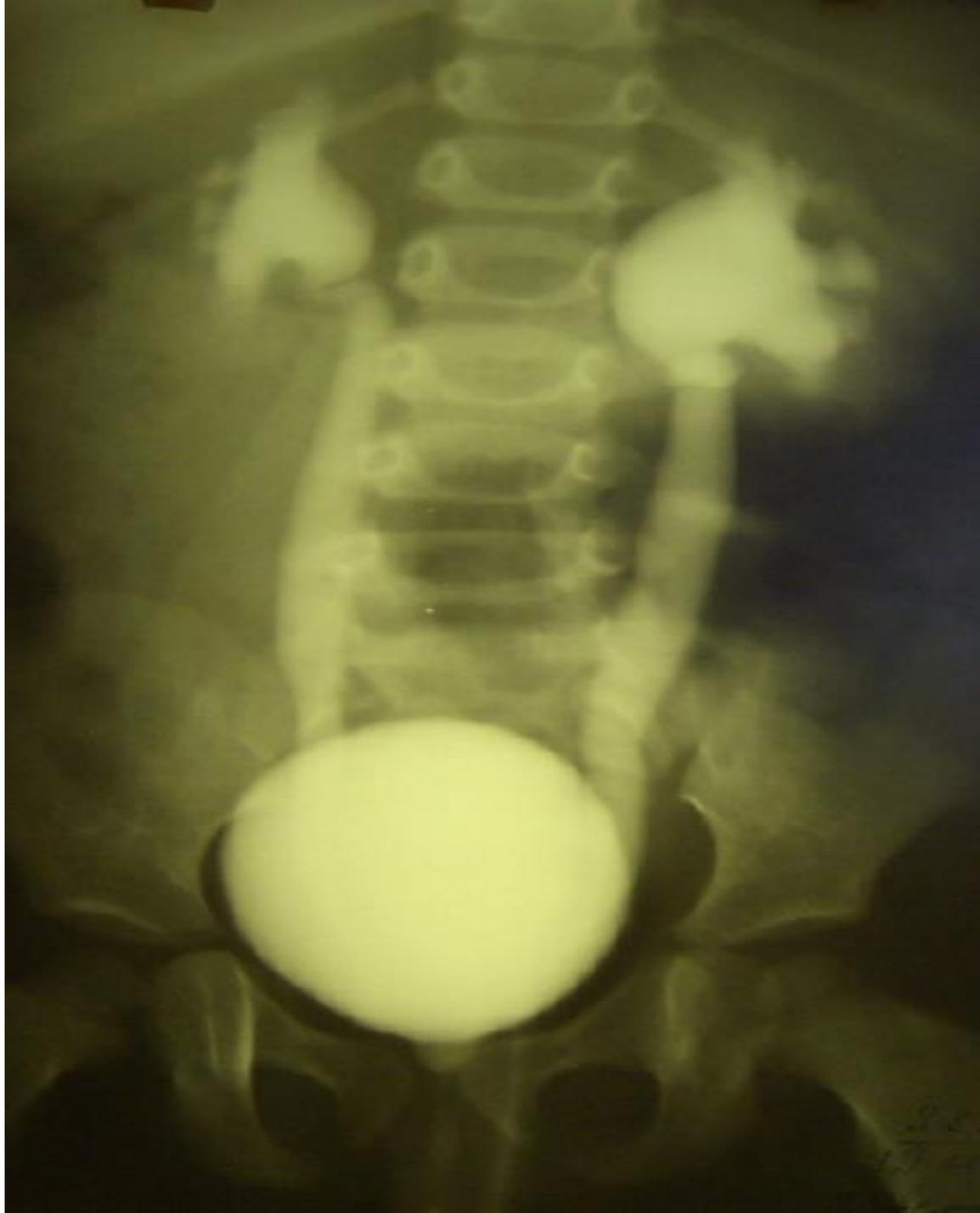

Уретероцеле:

22



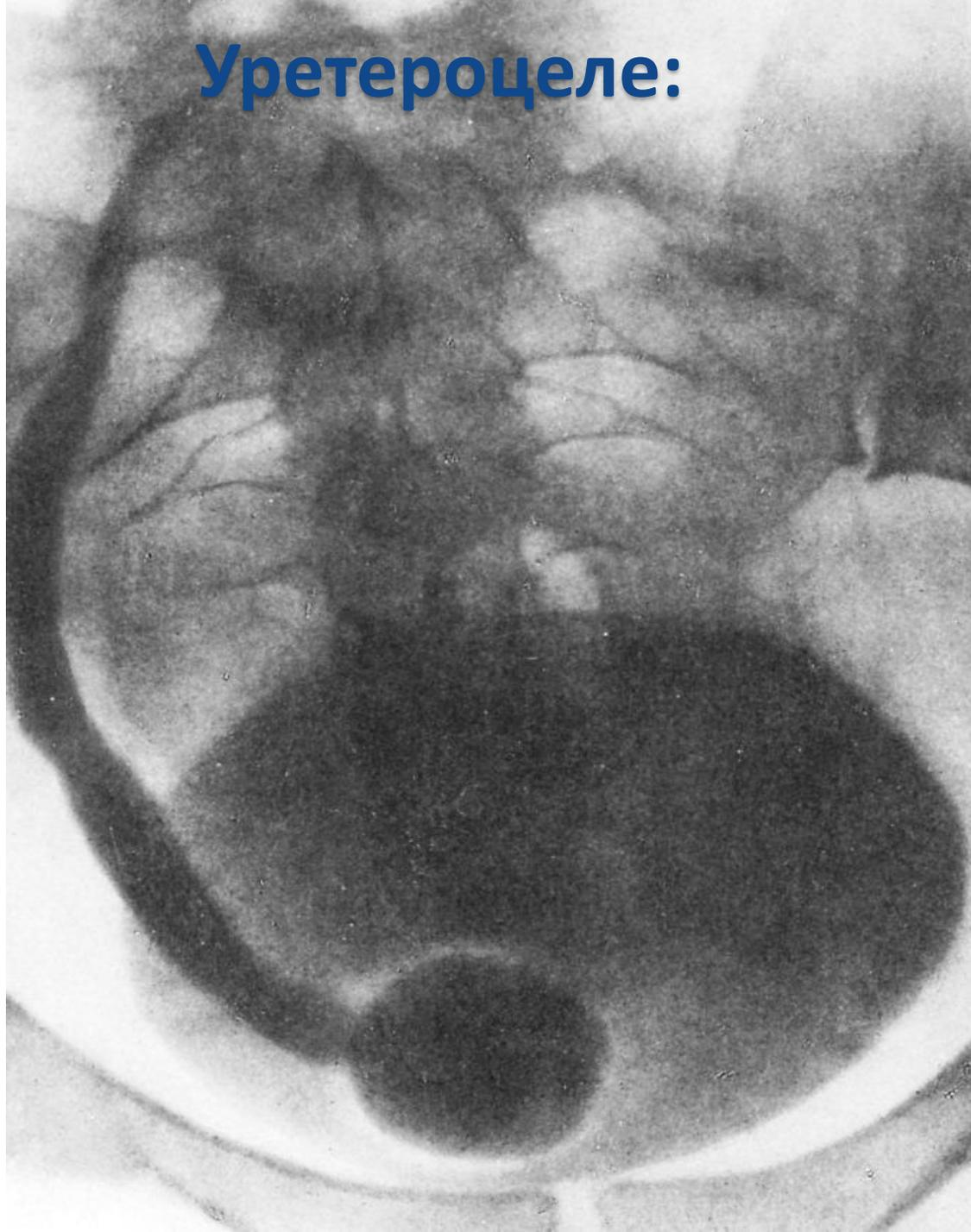

23



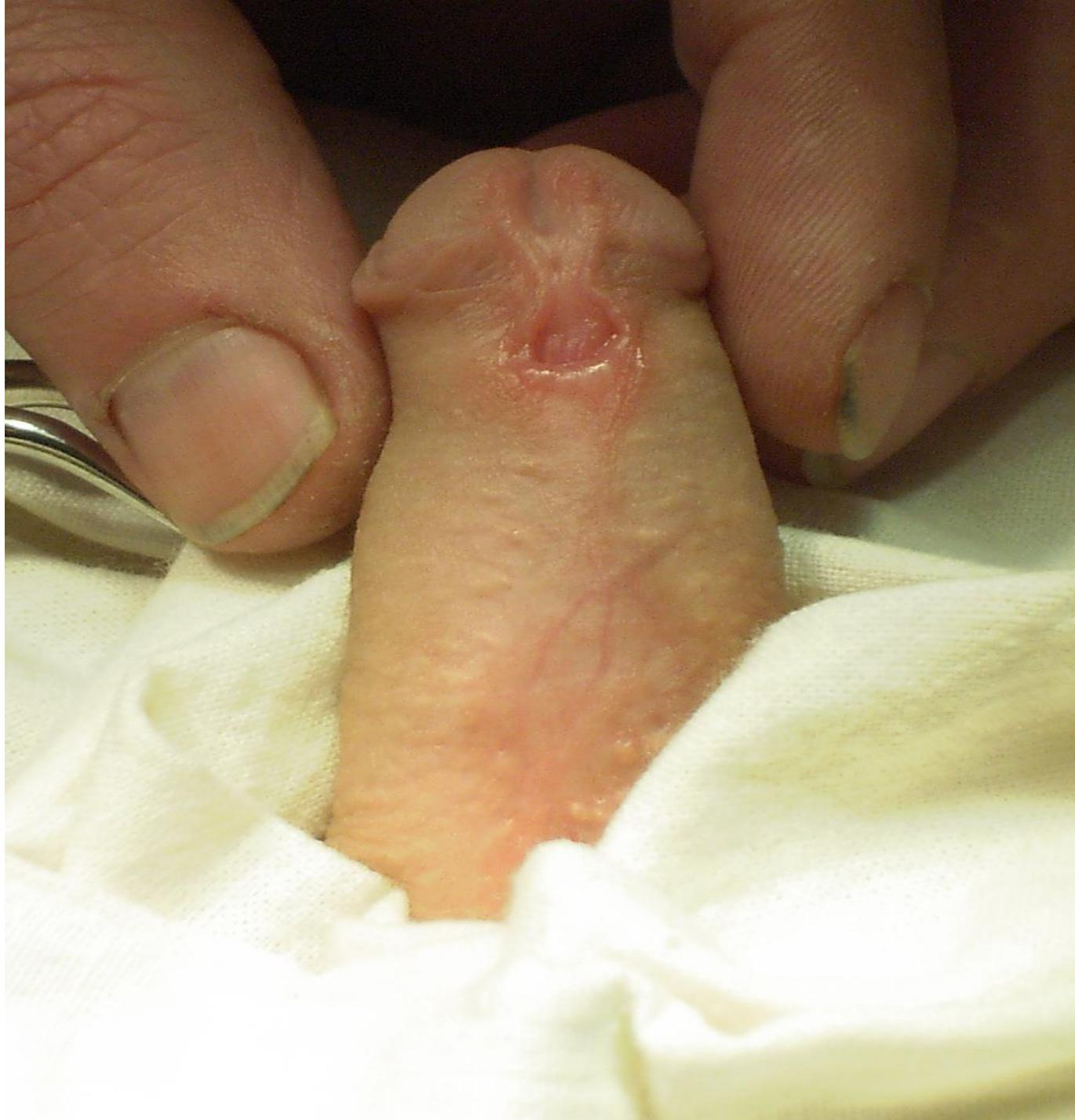

24

